Upper Limb Bony Landmarks

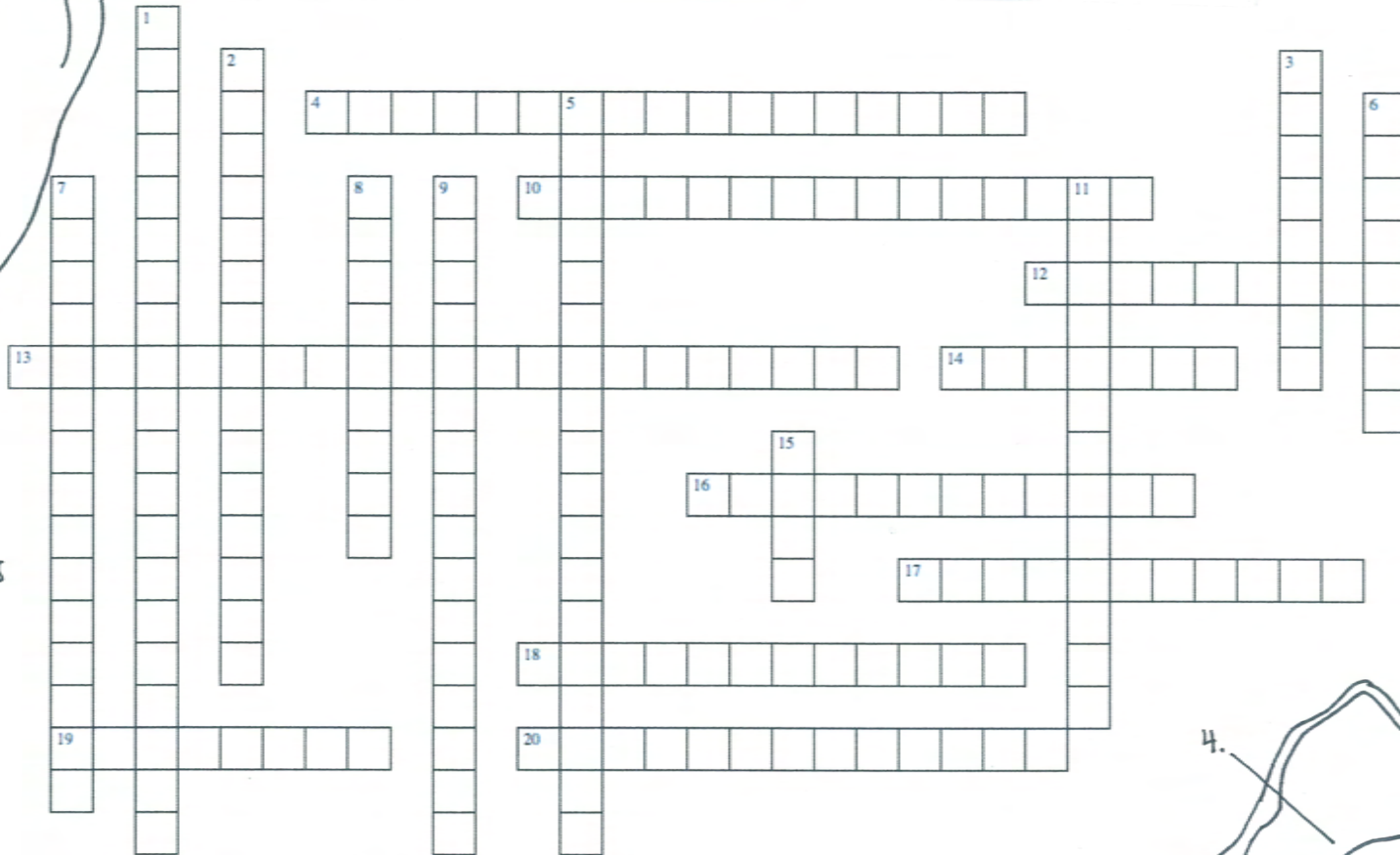

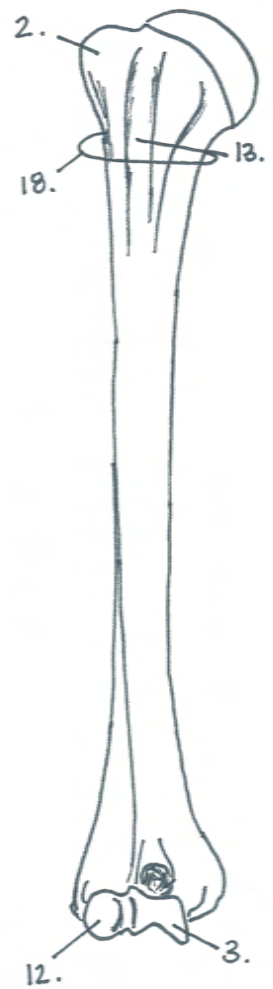

16. Joint btwn humerus + scapula?

5. Joint?



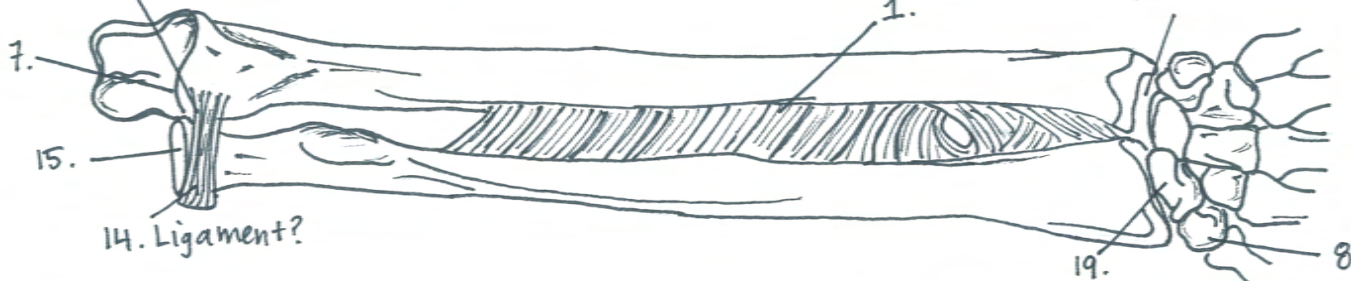

Anterior
R ARM



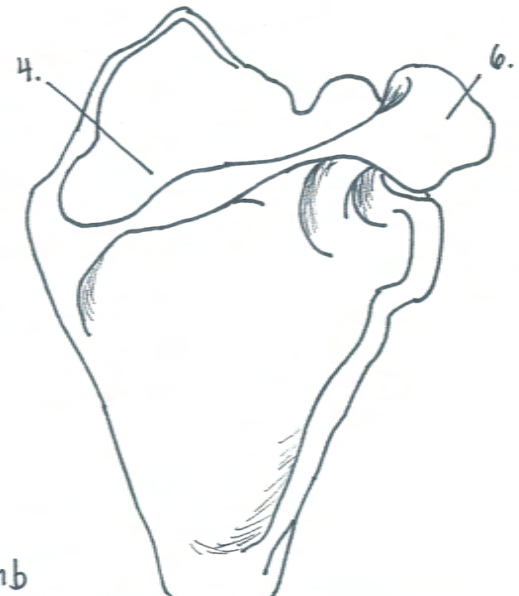

So Long To Pinky... Here Comes The Thumb